

EFRON GRADING SCALES FOR CONTACT LENS COMPLICATIONS

0 - NORMAL

1 - TRACE

2 - MILD

3 - MODERATE

4 - SEVERE

CONJUNCTIVAL REDNESS



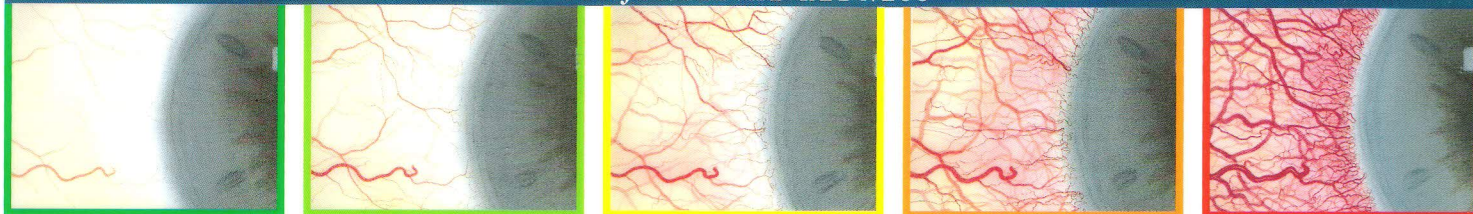

LIMBAL REDNESS



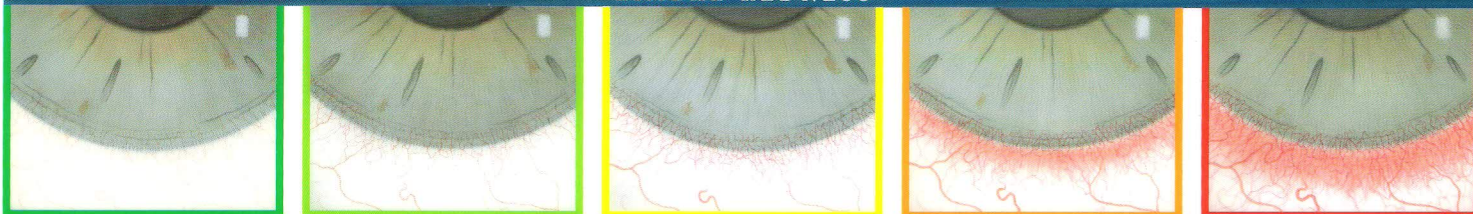

CORNEAL NEOVASCULARISATION



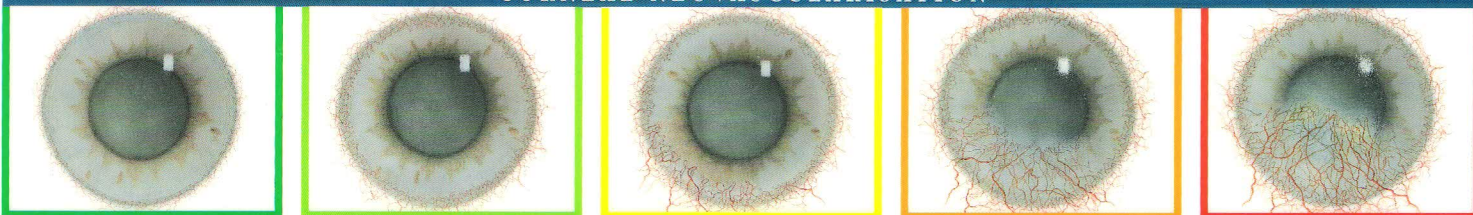

EPITHELIAL MICROCYSTS



CORNEAL OEDEMA



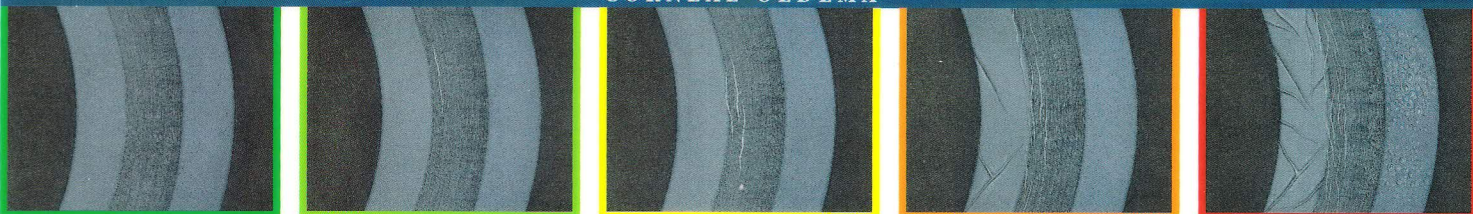

CORNEAL STAINING



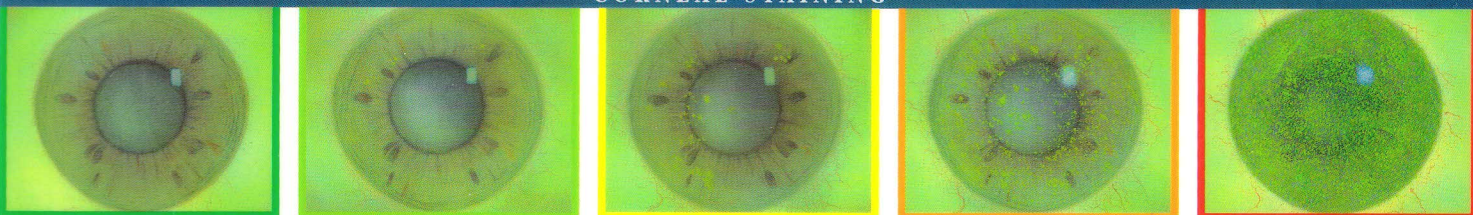

CONJUNCTIVAL STAINING



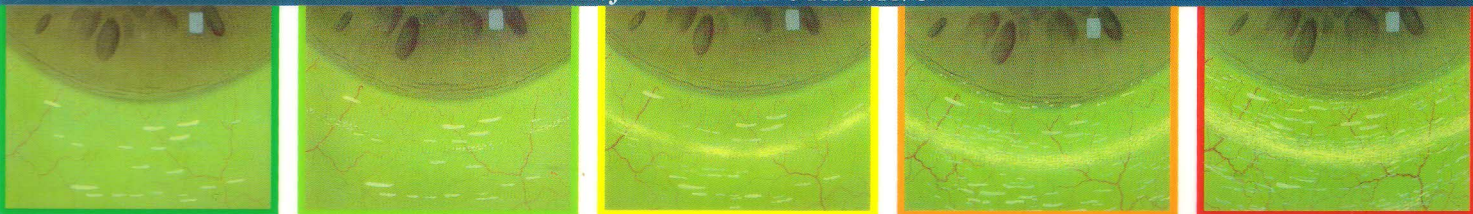

PAPILLARY CONJUNCTIVITIS



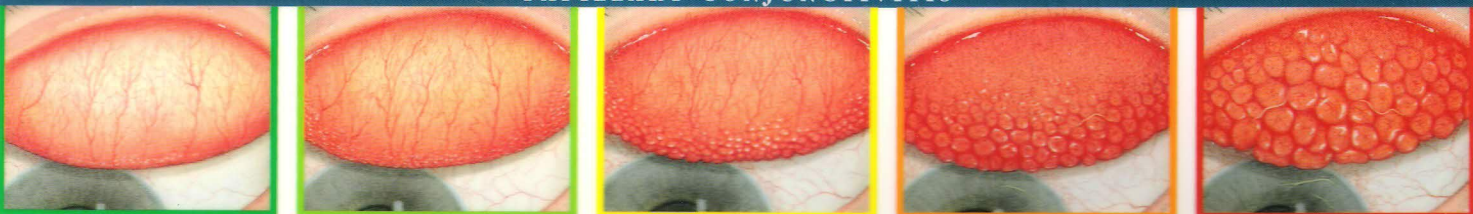

EFRON GRADING SCALES FOR CONTACT LENS COMPLICATIONS

0 - NORMAL

1 - TRACE

2 - MILD

3 - MODERATE

4 - SEVERE

BLEPHARITIS



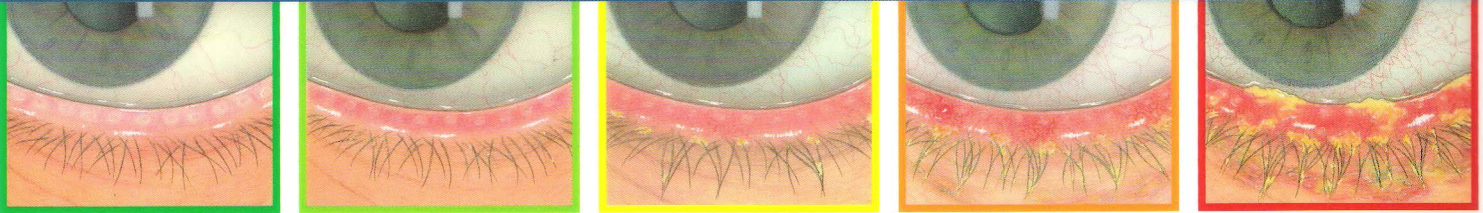

MEIBOMIAN GLAND DYSFUNCTION



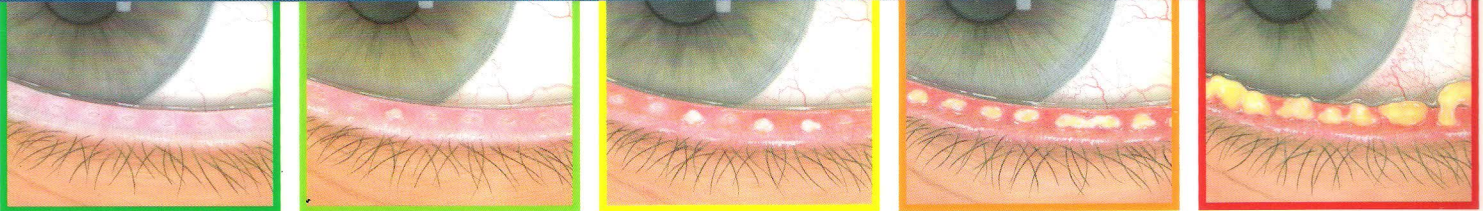

SUPERIOR LIMBIC KERATOCONJUNCTIVITIS



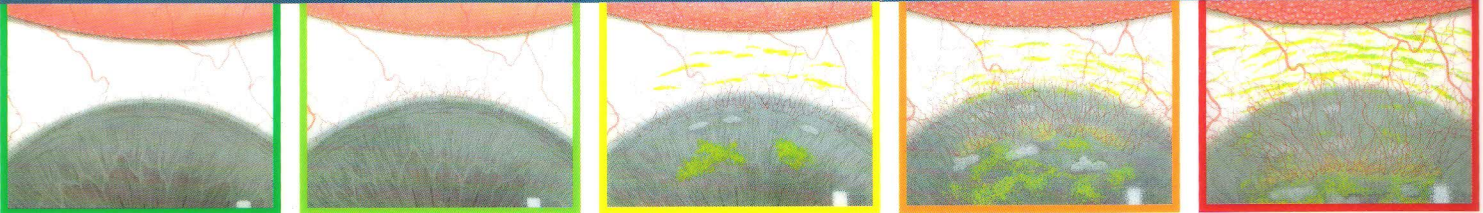

CORNEAL INFILTRATES



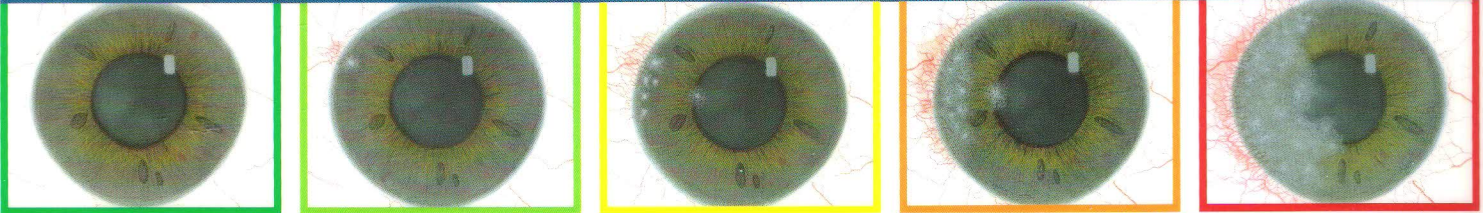

CORNEAL ULCER



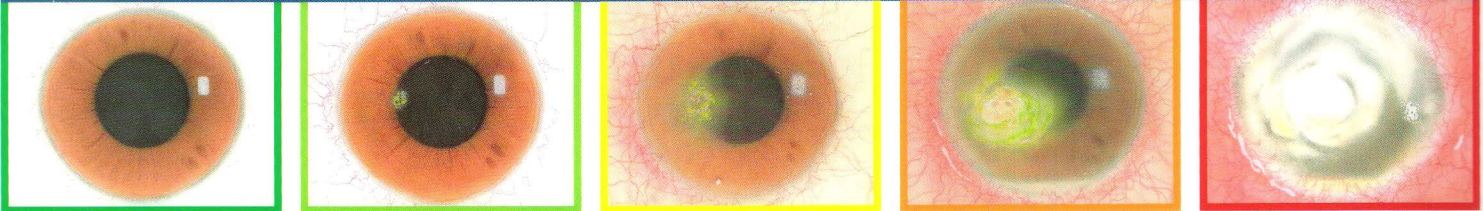

ENDOTHELIAL POLYMEGETHISM



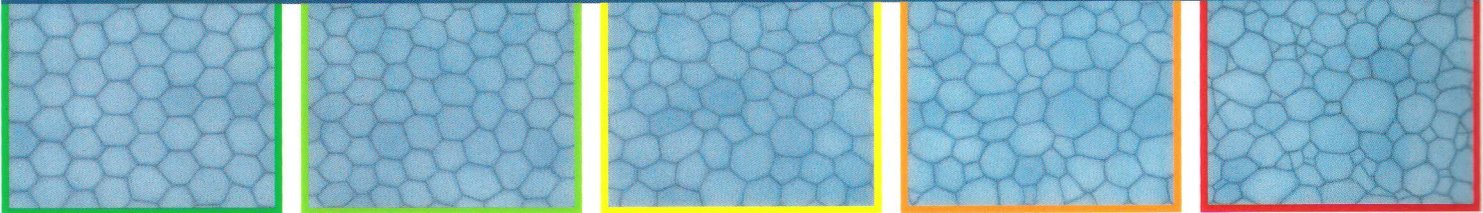

ENDOTHELIAL BLEBS



CORNEAL DISTORTION

